

Arteries

- a. vertebralis

- ACI -

- ACE:

Au – a. auricularis post

Oc – a. occipitalis

StyM – a. stylomastoidea

Te – a. temporalis superfic.

Ma – a. maxillaris

Fa – a. facialis a.

Pha – a. pharyngea asc.

Ly – a. lingualis

Thy – a. thyroid sup.



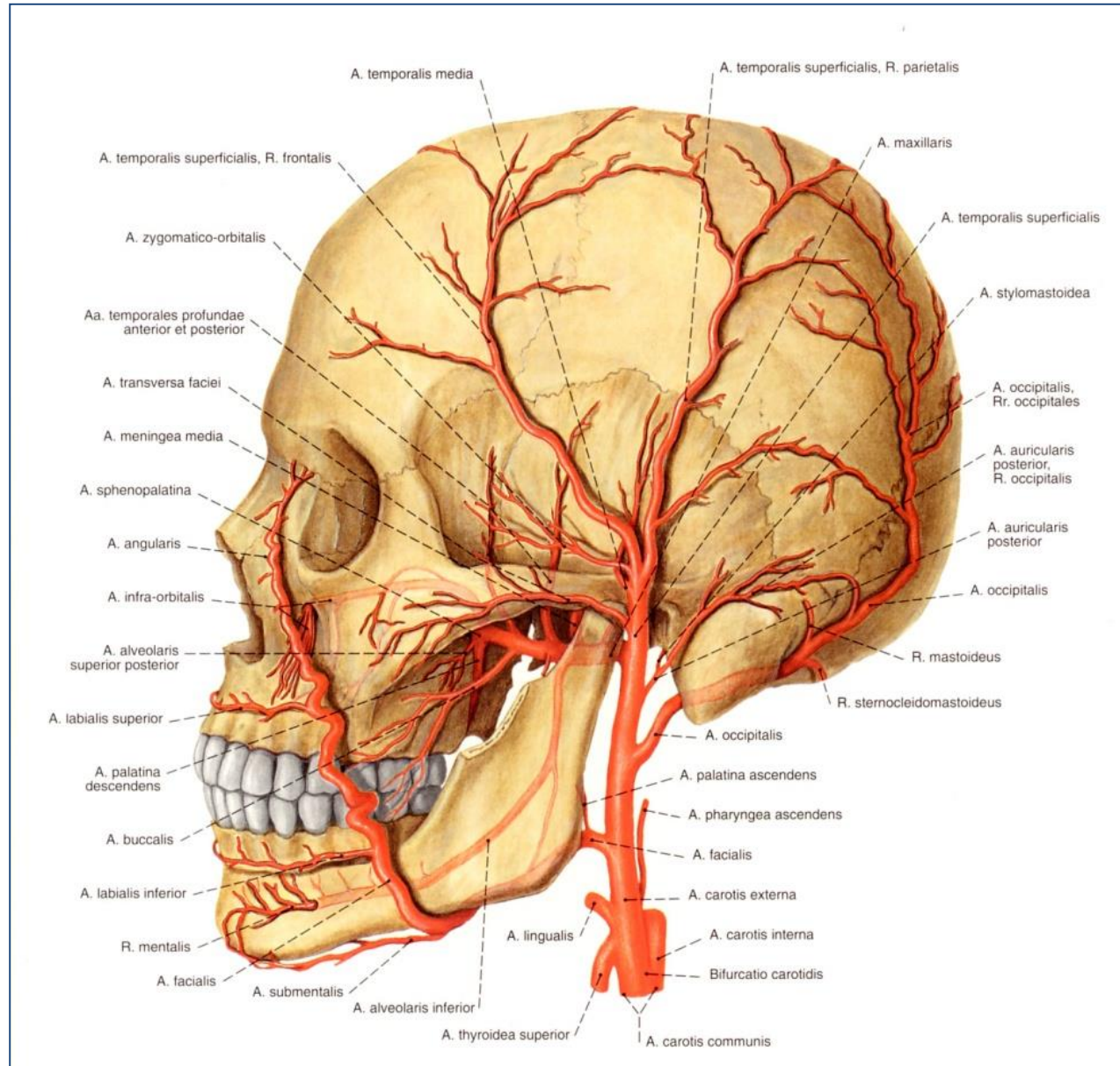

Blood and nerve supply of the pharynx



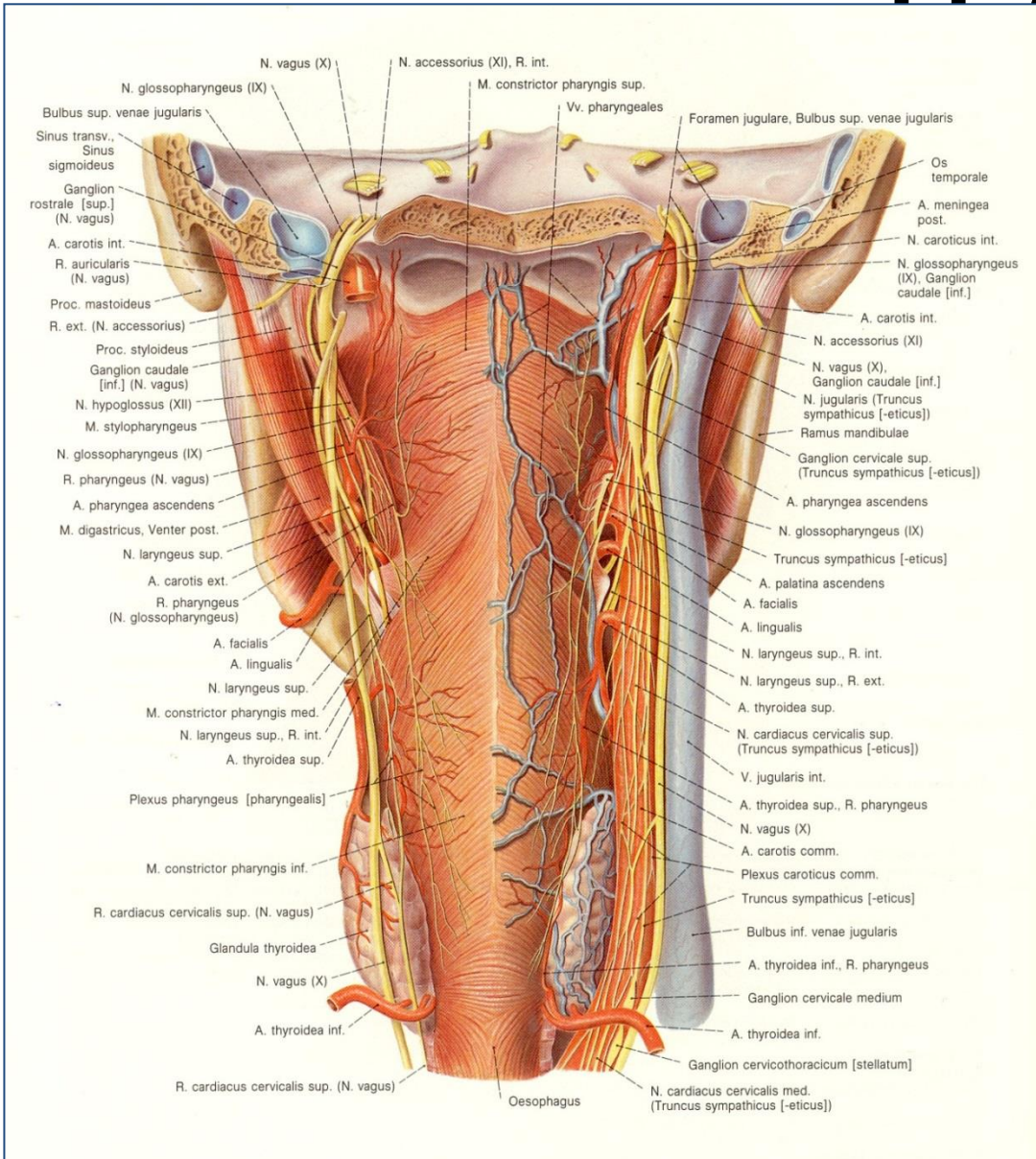

aa. pharyngea asc.
Rami pharyngeales:
aa. thyroidea sup.
aa. thyroidea inf.

vv. pharyngeales

Plexus pharyngeus:
Nervus glossopharyngeus (N. IX)
Nervus vagus (N. X)